## **Medical Quiz**

Saeed Alhindi, MD, CABS, FRCSI\*

A one-week-old male infant presented with bilateral breast swelling since birth. The swelling is increasing in size with time. No history of vomiting, fever or trauma. Look at the figure below and answer the following questions:

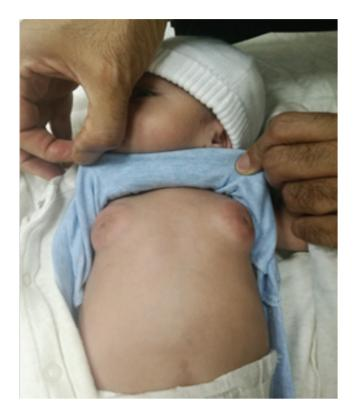

- Q1. Describe the findings in the figure.
- Q2. What is the most likely diagnosis?
- Q3. Mention two complications related to this condition.

Answers on page 261

\* Assistant Professor, Arabian Gulf University Consultant Pediatric Surgeon Department of Pediatrics Salmaniya Medical Complex P.O. Box 12, Manama Kingdom of Bahrain

E-mail: sjalhindi@gmail.com