Super-Selective Hepatic Angioembolization for Traumatic Hepatic Artery Laceration in a Child

Wael Hamed Ibrahim, MD, PhD* Omar Mohammed Omar, MSc** Hiba Omar Abduljawad, MB Bch BAO***

The liver is commonly injured through blunt abdominal trauma in children. Transaction of the hepatic artery and subsequent angioembolization is well reported in the adult population; however, the evidence of its effectiveness is lacking in pediatrics.

We report a case of a child who sustained a grade 3/4 liver injury with contrast blush as evidenced on CT scan. The case was treated by super-selective angioembolization with no major or minor complications. To our knowledge, this is the first case report of pediatric hepatic angioembolization in the Middle East.

Bahrain Med Bull 2017; 39(1): 47 - 49

Blunt abdominal trauma is a major cause of abdominal injury in children. The liver is the second most commonly injured organ followed by the spleen¹. Nonoperative management (NOM) became the main choice for hemodynamically stable patients with solid organ injury (SOI)²⁻⁴. The reported success rate of NOM in pediatrics reached up to 90%³. Adjunct arterial embolization, if indicated, increases the success of NOM. Data about the role of arterial angioembolization (AE) in treating traumatic hepatic arterial bleed in adults is abundant. However, the use of (AE) is not frequently reported for treatment of blunt solid organ injury in children, especially primary traumatic liver bleeding. Our case is a successful super-selective angioembolization of primary traumatic hepatic artery bleed in a child.

The aim of this presentation is to report a case of successful transarterial embolization in a child as one of the available safe options for the management of patients with hepatic tears.

THE CASE

A five-year-old male motorcycle passenger presented to the Emergency Department following a road traffic accident with abdominal pain and vomiting. Blood pressure on arrival was 107/78 mmHg and pulse rate was 114/min. Trauma survey revealed Glasgow Coma Scale of 12/15. Bruises to the right lower chest and abdominal distention was found. Focused Assessment with Sonography for Trauma (FAST) scan was positive for hemoperitoneum. Initial non-contrast abdominal CT showed grade 3/4 (American Association for the Surgery of Trauma Scale) liver laceration involving segment 7/8 with moderate hemoperitoneum. The patient was admitted to the Intensive Care Unit (ICU) for conservative management. Initial hemoglobin result was 5.4 gm/dl; therefore, he received two units of packed red blood cells and fresh frozen plasma.

One week later, the hemoglobin dropped to 6.4mg/dl and an additional unit of blood was transfused. Repeat CT with contrast revealed significant pooling of contrast adjacent to a branch of the right hepatic artery. Treatment using angiographic embolization was performed on day 10 of admission. There was minimal elevation of liver function tests postoperatively, which returned to baseline within three days. He was transferred to pediatric ward two days postoperatively. The patient developed no minor or major complications. Total hospital stay was 39 days. A follow-up ultrasound ten weeks postoperatively showed no residual scar or other abnormalities.

The procedure was performed in angiography suit using (Innova, GE, 2100 IQ) in the radiology department. Under aseptic technique and general anesthesia, a right common femoral artery access was secured by 4F sheath through which 4F pigtail catheter was manipulated over the guide wire and placed at the proximal part of the abdominal aorta. An abdominal angiogram was performed, which delineated coeliac trunk as well as superior mesenteric artery. A pigtail catheter was exchanged with Rebar micro-catheter 0.027, which was manipulated over hydrophilic microwire and cannulation of celiac trunk followed by selective celiac angiogram. Superselective cannulation of the right hepatic artery was performed followed by repeated angiograms, which revealed evident contrast extravasation through segment six feeding artery as well as area of devascularization indicating liver laceration, see figures 1 and 2. Super-selective cannulation of the bleeding artery was performed followed by embolization using Bead Block 300-500 mics (By BIOCOMPATIBLES UK). Postembolization angiogram was performed, which revealed no evidence of further bleeding, see figure 3. Femoral access sheath was removed, and hemostasis was secured by manual compression.

*** Senior House Officer Diagnostic Imaging Department of Diagnostic Imaging King Hamad University Hospital The Kingdom of Bahrain E-mail: wael.ibrahim@khuh.org.bh

^{*} Head of Department, Consultant Interventional Radiology

^{**} Registrar Diagnostic Imaging

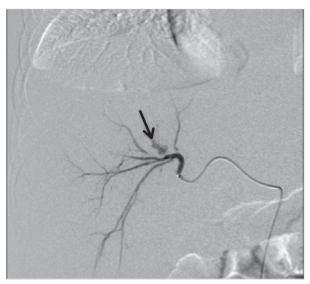

Figure 1: Selective Right Hepatic Artery Angiogram (Arterial Phase) Revealed Evident Extravascular Leaking (Arrow)

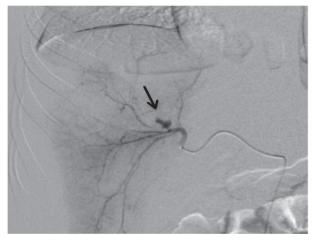

Figure 2: Delayed Arterial Phase Showed Persistent Contrast Leakage with No Wash Out (Arrow)

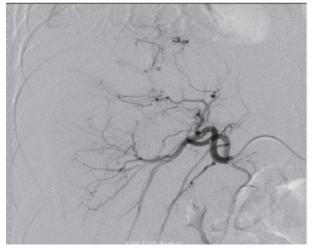

Figure 3: Post-Embolization Selective Hepatic Angiogram Revealed No Evident Leakage

DISCUSSION

The most common causes of abdominal trauma in children are motor vehicle and pedestrian accidents, 20% having liver injury^{1,4,5}. The extension of liver below the thoracic cage and their small body surface area makes the liver vulnerable to injury. The right lobe is most commonly injured, probably due to its size in both children and adults⁶. Hepatic artery bleed could be acute or delayed due to delayed hematoma rupture, arteriovenous fistulae, pseudo-aneurysm and arterio-biliary fistulae⁷.

Non-operative management has proved to be safe for blunt SOI injury, and such concept was propagated for pediatrics²⁻⁴. The natural history of SOI is not necessarily catastrophic to require surgical intervention and it could be diagnosed easily through CT scans⁸. Nonoperative management (NOM) involves close observation with strict bed rest, and may also involve intensive care unit admission, angioembolization and endoscopic procedures.

Pediatric patients have an extensive physiologic reserve that can mask the early physical signs of ongoing bleed, thus the presence of blush on CT indicates the necessity of intervention⁹. The concept of surgical hemostatic control is fading due to higher mortality rate and possible exacerbation of hemorrhage due to release of tamponed effect in the hemodynamically stable patients regardless of the grade of injury^{6,10-11}. Furthermore, localizing the hepatic artery in a bleeding liver is challenging and may incite more bleeding⁶. Operative management is currently reserved for hemodynamically unstable patients or multiple intra-abdominal injuries or in whom NOM has failed.

The introduction of angiography and subsequent AE in pediatrics can decrease the failure rate of NOM for SOI⁶⁻¹⁸. Fallon et al reported 12 children with successful hepatic AE for primary bleeding⁴. Recent studies reported 10 cases^{7,17}. Indications for hepatic AE for children were continuing hemorrhage and development of pseudo-aneurysm¹³. However, selection of patients for intervention largely depends on surgeons and interventionalists background, which may have led to variable reported rates of morbidity and mortality¹³. Some studies demonstrated successful use of AE in hemodynamically unstable patients^{7,10-11}. Another found that the main benefit for AE is the reduction in transfusion rate for these patients^{5,13-15}. One study concluded poor hemorrhage control with AE in patients who receive more transfusion before the procedure¹⁶. Fortunately, this was not encountered in our case.

The range of complications of angiography in pediatrics is similar to that of the adult population. Although there is hypothetical difficulty of angiography in pediatrics due to small vessels size; the reported complications rate is low. The majority of complications are minor, mostly angiography site hematoma⁴. Paupong et al reported a complication rate of 0.04% and nil mortality over ten years for all angiography procedures in a pediatric group¹⁷. Another study reported 4% mortality rate related to ineffective hemorrhage control; however, partially due to delayed intervention¹⁶. Other reported complications in hepatic AE cases include biloma requiring drainage, bile peritonitis, pleural effusion and rarely hepatic necrosis^{5,7,13-15}.

CONCLUSION

Hepatic AE is an important adjunct which could increase the success of NOM in the hemodynamically stable child. It is a safe, less invasive and time saving intervention, which should individualized based on patient selection.

Author Contribution: All authors share equal effort contribution towards (1) substantial contribution to conception and design, acquisition, analysis and interpretation of data; (2) drafting the article and revising it critically for important intellectual content; and (3) final approval of manuscript version to be published. Yes.

Potential Conflicts of Interest: No.

Competing Interest: No.

Sponsorship: No.

Acceptance Date: 12 February 2017.

Ethical Approval: Approved by the Research and Ethics Committee, King Hamad University Hospital.

REFERENCES

- Zwingmann J, Schmal H, Sudkamp NP, et al. Injury Severity and Localisations Seen in Poly Traumatised Children Compared to Adults and the Relevance for Emergency Room Management. Zentralbl Chir 2008; 133(1):68-75.
- Vane D, Keller M, Sartorelli K, et al. Pediatric Trauma: Current Concepts and Treatment. J Int Care Med 2002; 17: 230-49.
- 3. Gaines BA, Ford HR. Abdominal and Pelvic Trauma in Children. Crit Care Med 2002; 30 (11 Supp): S416-23.
- Wisner DH, Kuppermann N, Cooper A, et al. Management of Children with Solid Organ Injuries after Blunt Torso Trauma. J Trauma Acute Care Surg 2015; 79(2):206-14.
- Fallon SC, Coker MT, Hernandez JA, et al. Traumatic Hepatic Artery Laceration Managed by Transarterial Embolization in a Pediatric Patient. J Pediatr Surg 2013; 48(5): E9-12.

- Ohtsuka Y, Iwasaki K, Okazumi S, et al. Management of Blunt Hepatic Injury in Children: Usefulness of Emergency Transcatheter Arterial Embolization. Pediatr Surg Int 2003; 19(1-2):29-34.
- Bishav MA, Harpreet SB, Naved A, et al. Hepatic Vascular Injury: Clinical Profile, Endovascular Management and Outcomes. Indian Heart J. 2013; 65(1):59-65.
- Poletti PA, Mirvis SE, Shanmuganathan K, et al. CT Criteria for Management of Blunt Liver Trauma: Correlation with Angiographic and Surgical Findings. Radiology 2000; 216(2):418-427.
- van der Vlies CH, Saltzherr TP, Wilde JC, et al. The Failure Rate of Nonoperative Management in Children with Splenic or Liver Injury with Contrast Blush on Computed Tomography: A Systematic Review. J Pediatr Surg 2010; 45(5): 1044-9.
- 10. Christensen R. Invasive Radiology for Pediatric Trauma. Semin Pediatr Surg 2001; 10(1):7-11.
- Monnin V, Sengel C, Thony F, et al. Place of Arterial Embolization in Severe Blunt Hepatic Trauma: A Multidisciplinary Approach. Cardiovasc Intervent Radiol 2008; 31(5):875e882.
- Nellensteijn D, Porte RJ, van Zuuren W, et al. Paediatric Blunt Liver Trauma in a Dutch Level 1 Trauma Center. Eur J Pediatr Surg 2009; 19(6):358-61.
- Schuster T, Leissner G. Selective Angioembolization in Blunt Solid Organ Injury in Children and Adolescents: Review of Recent Literature and Own Experiences. Eur J Pediatr Surg 2013; 6(23):454-63.
- Wahl WL, Ahrns KS, Brandt MM, et al. The Need for Early Angiographic Embolization in Blunt Liver Injuries. J Trauma 2002; 52(6):1097-101.
- Hagiwara A, Yukioka T, Ohta S, et al. Nonsurgical Management of Patients with Blunt Hepatic Injury: Efficacy of Transcatheter Arterial Embolization. AJR Am J Roentgenol 1997; 169(4):1151-6.
- Letoublon C, Morra I, Chen Y, et al. Hepatic Arterial Embolization in the Management of Blunt Hepatic Trauma: Indications and Complications. J Trauma 2011; 70(5):1032-6; discussion 1036-7.
- Vo NJ, Althoen M, Hippe DS, et al. Pediatric Abdominal and Pelvic Trauma: Safety and Efficacy of Arterial Embolization. J Vasc Interv Radiol 2014; 25(2):215-20.
- Puapong D, Brown CV, Katz M, Et Al. Angiography and the Pediatric Trauma Patient: A 10-Year Review. J Pediatr Surg 2006; 41(11):1859-63.