

Medical Quiz

Saeed Alhindi, MD, CABS, FRCSI*

A one-day-old male preterm baby presented with abdominal distension and bilious vomiting. No history of feeding difficulty or fever. The birth weight was 900 grams.

Look at the figures below and answer the following questions:



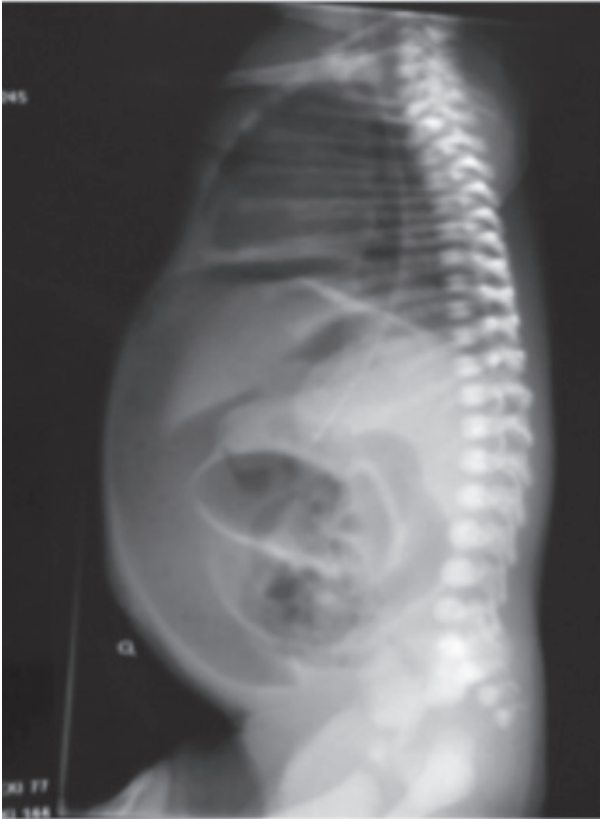

Figure 1



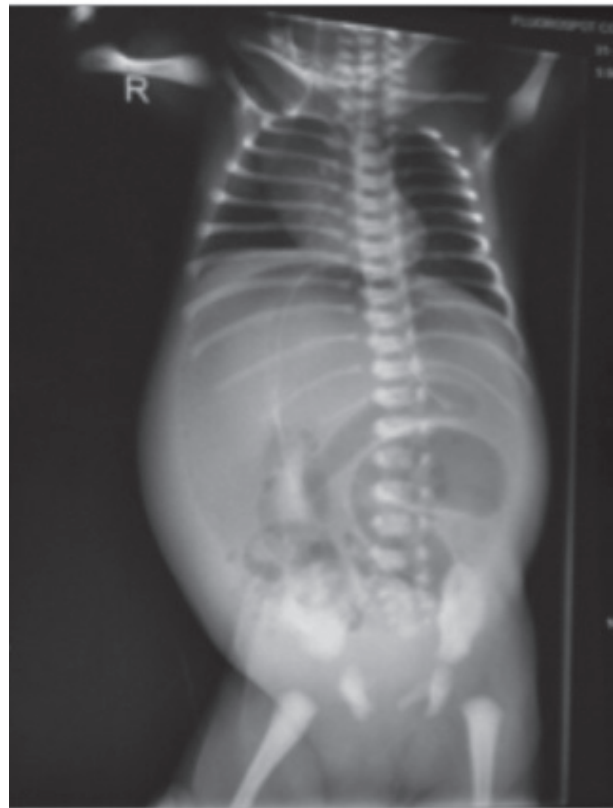

Figure 2

Q1. Name the radiological view in figure 1 and figure 2.

Q2. Describe the findings in figure 1 and figure 2.

Q3. What is the most likely diagnosis?

Answers on page192

* Assistant Professor, Arabian Gulf University
Consultant Pediatric Surgeon
Department of Pediatrics
Salmaniya Medical Complex
P.O. Box 12, Manama
The Kingdom of Bahrain
E-mail: sjalhindi@gmail.com