Granuloma Annulare Arising at Sites of Healed Herpes Zoster: A Case Report

Awad Hasan Al-Tarawneh, MD*

A 19 year old, otherwise healthy male patient who developed granuloma annulare at the sites of previous herpes zoster infection is presented. Only few similar cases have been reported.

Bahrain Med Bull 1998; 20 (4): 153-4

Granuloma annulare is a chronic benign inflammatory dermatosis of unknown etiology. It can affect any age group, but it is more common among those aged 30 years or less.

Granuloma annulare has been described at sites of healing tuberculin test^{1,2} and at sites of previously documented herpes zoster infection^{1,3,4}. Preceding trauma⁵, sun exposure⁵, insect bite^{6,7}, varicella infection⁸ and verruca vulgaris⁹ have also been associated with the development of granuloma annulare. We present a young patient who developed granuloma annulare at the sites of healed herpes zoster infection.

THE CASE

In December 1997 a 19 year old, otherwise healthy Jordanian male patient presented to the dermatology clinic with mildly itchy skin eruption over his right upper back of two years duration at the same sites of a healed previous skin lesions which were diagnosed as herpes zoster three months before the appearance of the present lesions. The course of herpes zoster was smooth.

On skin examination there were multiple dark red, firm papules and plaques and few hyperpigmented macules over his right upper back in a zosteriform distribution (Figure 1).

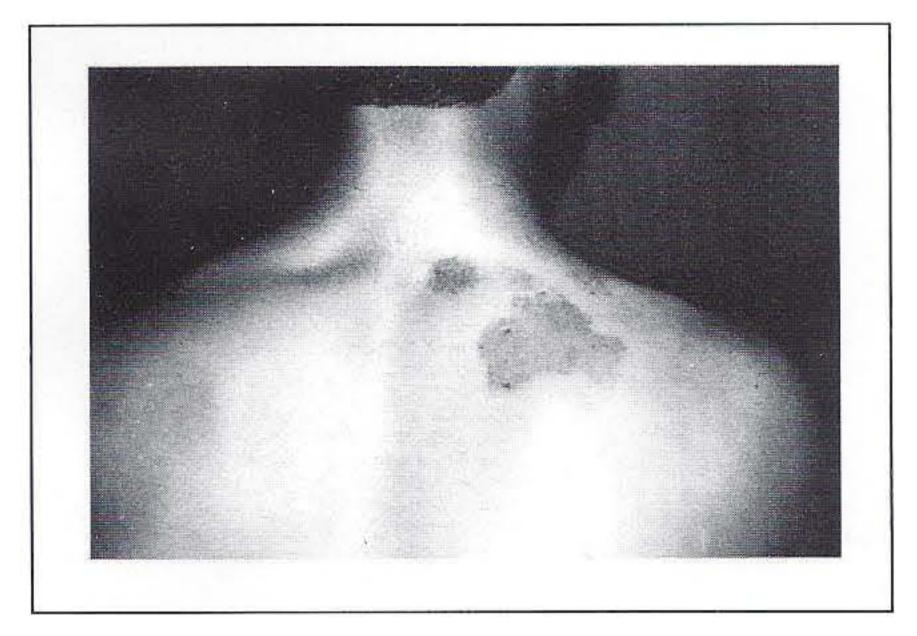

Figure 1. Multiple dark red papules and plaques and few hyperpigmented macules in a zosteriform pattern in the right upper back.

Skin biopsy was performed and showed moderately dense mid-dermal interstitial histiocytic infiltrate, containing few multinucleated giant cells and few eosinophils with increased dermal mucin and foci of altered dermal collagen consistent with granuloma annulare. PAS stain was negative for fungal organisms. Other laboratory and radiological tests including complete blood count and differential, ESR, fasting blood sugar, glucose tolerance test and chest X-Ray were normal.

The patient was started on topical steroid (Betamethazone propionate 1%). Two months later, he came back for follow up and showed good symptomatic relief and regression of some lesions.

DISCUSSION

Granuloma annulare has different clinical and histopathological presentations. Clinically there are; localized, generalized, erythematous, subcutaneous and perforating types 10-12. Histologically two patterns of granuloma annulare can be seen 10-12; interstitial pattern and palisading pattern. Combination of these two histological patterns can be seen in the same lesion 11.

Granuloma annulare arising at the site of previous herpes zoster is rare and to the best of our knowledge only nine cases (except our case) have been reported including one case of granuloma annulare perforans 11. Four patients out of the reported nine cases had chronic lymphocytic leukemia 13 and one patient had Lennert's lymphoma (Lymphoepithelial cellular lymphoma) 11. Granuloma annulare arising at the sites of previous herpes zoster infection has also been reported to occur in healthy persons 14,15 as it is the case in our patient.

Granuloma annulare can occur at the site of resolving and healed lesions of herpes zoster¹⁵. The onset of granuloma annulare after herpes zoster infection varied from one week to eight months, but usually within two months¹⁴. In our patient the onset of granuloma annulare lesions was three months after herpes zoster infection.

Other granulomatous reaction that can develop in herpes zoster scars is sarcoidal granuloma¹⁶. Herpes zoster can be followed locally by other skin diseases such as psoriasis,

^{*} Jordanian Board of Dermatology Fellowship in Dermatopathology (Boston) USA. Department of Dermatology King Hussein Medical Center Amman, Jordan

morphea, HIV-associated Kaposi's sarcoma, and leukemic infiltrate^{11,17}.

The occurrence of granuloma annulare at the site of previous herpes zoster infection is believed to be atypical delayed hypersensitivity immune reaction to herpes zoster /varicella virus antigen(s) or a tissue antigen altered by the virus⁶. It has also been suggested that this presentation of granuloma annulare may be as a result of Koebner phenomenon (isomorphic phenomenon)^{3,4}.

Both histopathological patterns of granuloma annulare; the interstitial and the palisaded have been described in cases of granuloma annulare arising at the site of previous herpes zoster infection ^{11,13,14,15,18}. Our patient showed the interstitial pattern. Most reported patients showed good response to topical or intralesional steroid therapy ¹⁵ as did our patient.

CONCLUSION

In conclusion one should think of granuloma annulare in a patient who had herpes zoster infection and started to have papular lesions at the sites of resolving or healed herpes zoster lesions. This zosteriform pattern of clinical presentation can be added to the rare clinical variants of granuloma annulare.

REFERENCES

- Beer WE, Jones EW. Granuloma annulare following tuberculin Heaf tests. Trans St Johns Hosp Dermatol Soc 1966;52:68.
- Fisher I. An unusual histologic change seen in the intracutaneous tuberculin reaction. J Invest Dermatol 1954;23:233-5.
- Guill MA, Goette DK. Granuloma annulare at sites of healing herpes zoster. Arch Dermatol 1978;11:1383.
- Packer RH, Fields JP, King LE jr. Granuloma annulare in herpes zoster scars. Cutis 1984;34: 77-9.
- 5. Muhlbauer JE. Granuloma annulare., J Am Acad Dermatol

- 1980;3:217-30.
- 6. Moyer DG. Papular granuloma annulare. Arch Dermatol 1964;89:41-5.
- 7. Curwen W. Granuloma annulare, multiple, suggesting insect bite reaction. Arch Dermatol 1963;88:355-6.
- 8. Klein P, Levy RS. Granuloma annulare. Arch Dermatol 1984;120:578. [Letter to Editor].
- Ward WH. Warts and granuloma annulare. Br. Med J 1956;2:1484.
- Dabski K, Winkelmann RK. Generalized granuloma annulare: Histopathology and immunopathology; systemic review of 100 cases and comparison with localized granuloma annulare. J Am Acad Dermatol 1981;20:28-39.
- Krahl D, Hratschuh W, Tilgen W. Granuloma annulare perforans in herpes zoster scars. J Am Acad Dermatol 1993;29: 859-62.
- Eledr D, Elenitsas R, Jaworsky C, et al. Lever's Histopathology of the skin. 8th edn. Lippincott:Raven, 1997:328-30.
- Zanolli MD, Powell BL, McCalmont T, et al. Granuloma annulare and disseminated herpes zoster. Int J Dermatol 1992;1:55-7.
- Hayakawa K, Mizukawa Y, Shiohara T, et al. Granuloma annulare arising after herpes zoster. Int J Dermatol 1992;10:745 6.
- Friedman SJ, Fox BJ, Albert HL. Granuloma annulare arising in herpes zoster scars. J Am Acad Dermatol 1986;14:764-70.
- Bisaccia E, Scarborough DA, Carr RD. Cutaneous sarcoid granuloma formation in herpes zoster scars. Arch Dermatol 1983;119:788-9.
- Niedt GW, Prioleau PG. Kaposi's sarcoma occurring in a dermatome previously involved by herpes Zoster. J Am Acad Dermatol 1988;18:448-51.
- Wright AL. Granuloma annulare following herpes zoster, Int J Dermatol 1992;9:672 [letter to Editor].