Medical Quiz

Akbar M Mohammad, MD



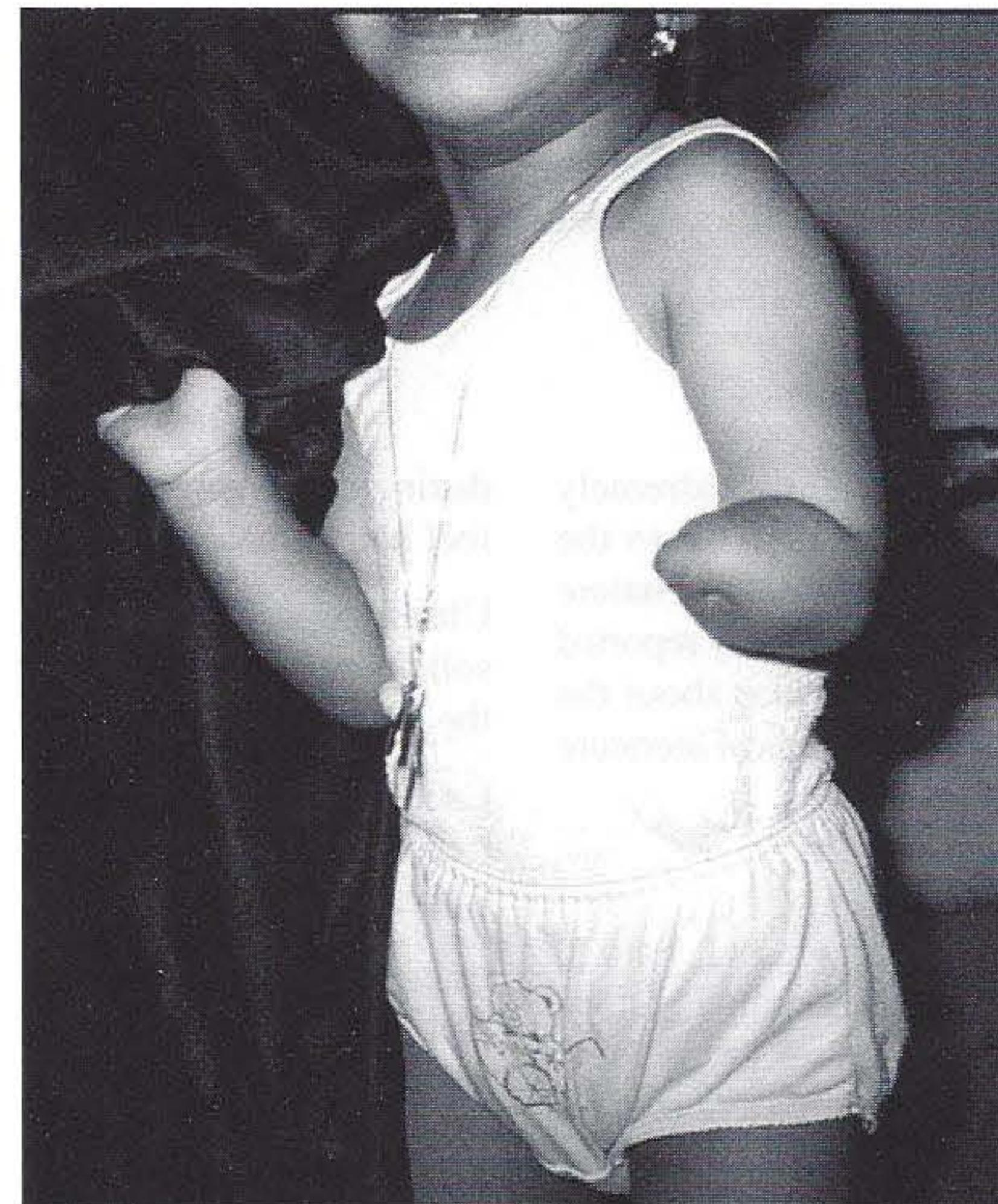

This four year old girl was born with the deformity seen in the picture.

1. What is the deformity ?
2. Name the medication(s) that may cause such a deformity if taken during early pregnancy ?
3. What should be the line(s) of management of such a deformity?

Answer on page 159