

## **Medical Quiz**

Nada Sayed Hassan Al-Yousuf. FRCS(Ed)

This 54 year old male had a corneal transplant 3 months ago. He complains of mild ocular irritation and blurring of vision. He was on topical steroids QDS on presentation. He has been having these symptoms for the past four weeks.



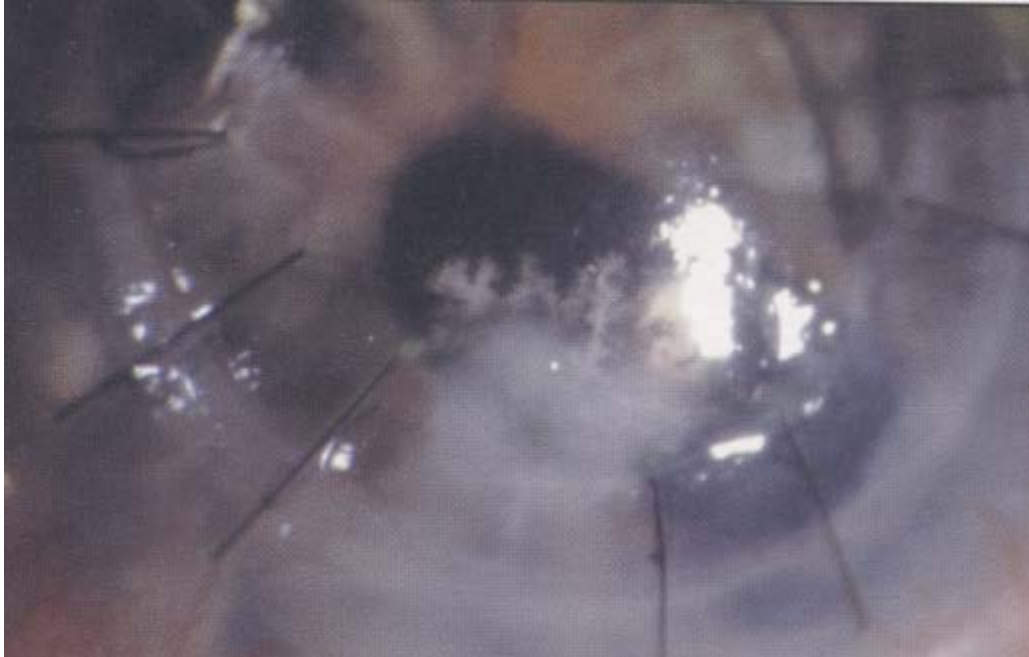

Q1. What is the diagnosis?

Q2. What is the causative organism?

Q3. What is the management?

Q4. What explains the absence of ocular inflammation and the white cell infiltrate?