

## **Medical Quiz**

Saeed Al Hindi, MD, CABS, FRCSI\*

One day-old infant born with history of severe respiratory distress, which developed immediately after birth. After examination, the infant was intubated and chest x-ray was done.



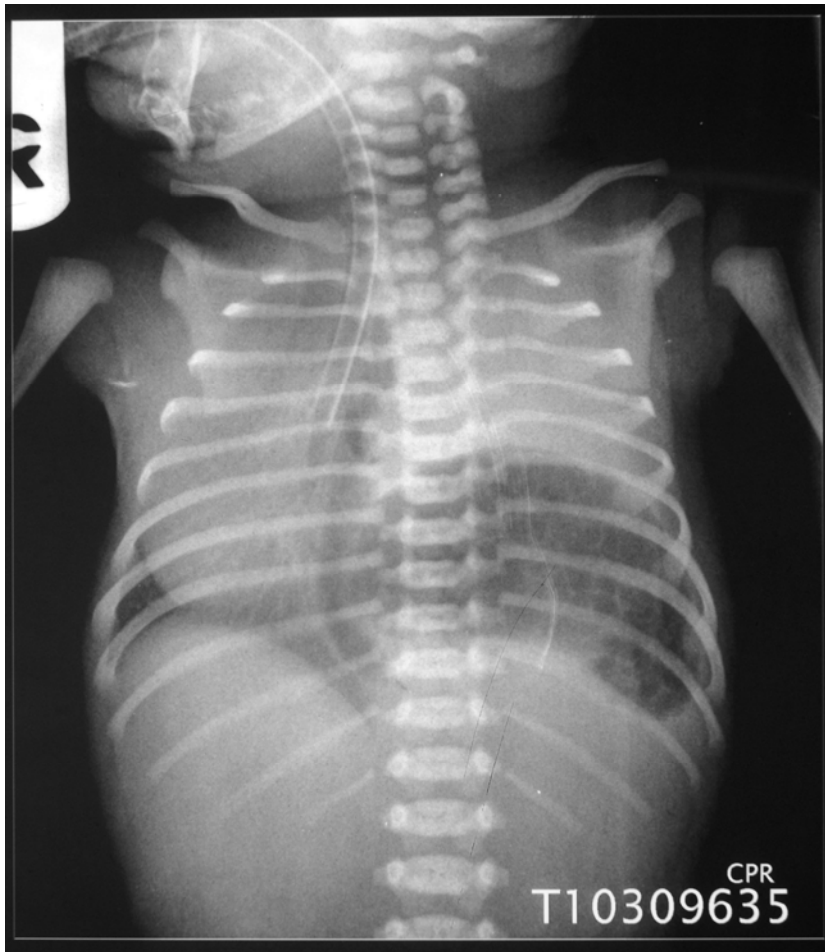

**Look at the r-ray and answer the following questions:**

Q.1: Describe the findings in the x-ray?

Q.2: What is the most likely diagnosis?

Q.3: What are the other two differential diagnoses in this patient?