

MEDICAL QUIZ

Saeed Al Hindi, MD, CABS, FRCSI*

A seven-day-old preterm infant presented with severe abdominal distention developed immediately after feeding. The general condition of the infant deteriorated rapidly. Abdominal x ray was taken after intubation.



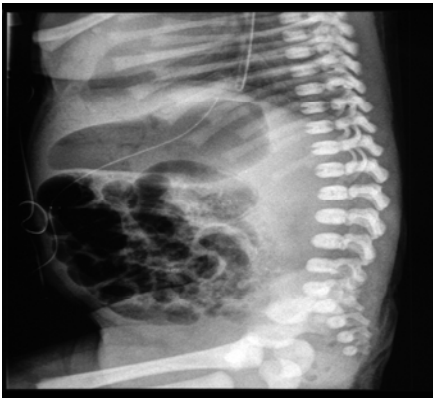

Figure 1

Q1. What is the most likely diagnosis?

Q2. Identify two signs in this x-ray?

.....

* Consultant Pediatric Surgeon
Department of Surgery
Salmaniya Medical Complex
Kingdom of Bahrain