Metastatic Breast Cancer of the Cervix Presenting in Labor

Shayma Alheeti BSc, MD* Abida Qureshi, MBBS, MCPS, FRCOG**
Naseem Ansari MBBS, FRCPath, DDerm, DipRCPath, MD***
John F. Murphy, MD, FRCOG****

ABSTRACT

While breast cancer can metastasize to the ovaries and body of the uterus, it is rare to be found in the cervix.

We report a case with known lobular carcinoma of the breast who presented in labor with metastatic breast disease. On examination she was found to have a fungating mass in her cervix. Histology confirmed that the tumor was a metastasis from her breast carcinoma.

Bahrain Med Bull 2014; 36(2):112-113

INTRODUCTION

Metastatic tumors in the cervix are uncommon¹. The source of metastasis has been reported from the gastrointestinal tract, the lung, the pancreas and the gallbladder². Secondary melanoma of the cervix has also been reported. Metastatic breast cancer in the cervix is very rare^{3,4}.

The aim of this report is to present a case of metastatic breast cancer presenting as a fungating mass in labor. To the best of our knowledge, we believe this is the first report of such case.

THE CASE

A forty-year-old woman (gravid 8, para 7) presented to the hospital with a breast lump. Her past medical and surgical history was unremarkable. She never had a mammogram or a cervical smear. The breast mass was painless, large (2x2 cm), irregular, mobile and nodular. Fine needle aspiration cytology (FNAC) was performed under ultrasound guidance. The cytology demonstrated right breast malignancy, lobular in nature (C5). The patient refused any further investigation or treatment despite much counseling.

She presented 5 months later at the antenatal clinic. She was 16 weeks advanced in pregnancy. She refused again any further investigation or treatment for her breast cancer. Antenatal care was uneventful. She attended the hospital regularly. Her fetus grew at a normal rate. She went into spontaneous labor at 39 weeks. On examination, the fetus was well-grown and the presentation was cephalic. On vaginal examination, a large fungating mass was found in the cervix. Delivery was performed by Caesarian section. The female infant was in good condition at birth and continued to thrive. The breast cancer was clinically more advanced than on initial presentation; it was larger and fixed to the chest wall.

- * Resident
- ** Consultant

Department Obstetrics and Gynecology

*** Professor of Pathology & Consultant Pathologist Department of Pathology Bahrain Defense Force Hospital

****Professor Obstetrics and Gynecology

RCSI, Kingdom of Bahrain

Email: shaymaalheeti@yahoo.com

The day following delivery, she had an examination under anesthesia. The cervix contained large nodular and fungating masses on the anterior and posterior lips. There was an extension to the right parametrium. A cervical biopsy demonstrated metastatic invasive lobular breast carcinoma. ER (Allred score 8/8), PR (Allred score 7/8) and HER2/neu were found negative. A trucut biopsy of the right breast mass revealed invasive lobular carcinoma (B5b). The biopsies from the cervix and breast showed identical tumors, see figures 1 and 2. CT scan of the chest, abdomen, pelvis and brain showed no evidence of further metastatic disease.

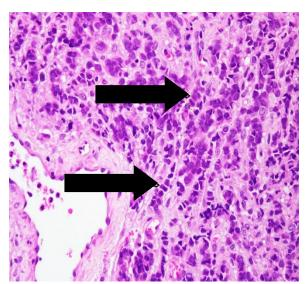

Figure 1: Higher Magnification of Tumor Cells in Cervical Stroma in Single File Pattern

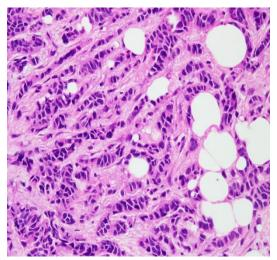

Figure 2: Invasive Breast Lobular Carcinoma

Six months later, following three cycles of standard neoadjuvant chemotherapy including seven cycles of Taxol, the patient underwent a modified right mastectomy and right axillary lymphadenectomy. She made an uneventful recovery. The histology showed a mixed ductal and multicentric lobular carcinoma grade 2 with the involvement of four of the six lymph nodes. The epidermal growth factor (HER2/neu) was negative. Two months later, the patient received radiotherapy and hormonal therapy. A PET scan was reported negative. The patient continued to attend for follow-up and was clinically well.

DISCUSSION

Breast cancer is the most common cancer affecting women, representing 30% of malignancies in females^{5,6}. Metastases to the genital tract from extra pelvic primary malignancies most commonly involve the ovary (75.8%) and the vagina (13.4%)⁶. Metastases to the body of the uterus are less common (8.1%) and the cervix is rarely involved (3.4%). It is thought that oxygen tension in the ovaries and other metabolic features make it a preferred site for metastatic disease. It is reported that the cervix is a less usual site because of the smallness of the organ, not abundant blood supply and having just one afferent drainage system^{7,8}.

Cervical cancer is the most common cancer in pregnant women and breast cancer is second. Breast cancer is diagnosed in one in 3,000 pregnancies⁹. It is reported that breast cancer associated with pregnancy has the worst prognosis^{9,10}. The prognosis could be associated with hormonal and physiological changes in the breast, masking evidence of malignancy and resulting in delayed diagnosis¹⁰. Breast cancer in pregnancy occurs in a younger population who may have the characteristic of high risk of metastases, high-grade malignancy and negative estrogen receptor; these younger women may have a poor prognosis¹¹. It is speculated that the present case of cervical metastasis was related to the pregnancy.

CONCLUSION

The association of malignancy with pregnancy presents difficult diagnostic and management problems. Women having breast cancer and pregnancy should have the same diagnostic techniques as non-pregnant women. When using diagnostic radiation, appropriate shielding of the fetus should be used. In a similar way, the mother should have the most appropriate treatment for her condition, though some modifications may be made.

We recommend that when breast cancer occurs in association with pregnancy, the mother should have a cervical smear as part of the initial assessment and have a pelvic examination at each antenatal visit.

Author contribution: All authors share equal effort contribution towards (1) substantial contribution to conception and design, acquisition, analysis and interpretation of data; (2) drafting the article and revising it critically for important intellectual content; and (3) final approval of manuscript version to be published. Yes.

Potential conflicts of interest: None.

Competing interest: None. **Sponsorship:** None.

Submission date: 26 February 2014. **Acceptance date:** 3 April 2014.

Ethical approval: Approved by Department Obstetrics and Gynecology, BDF hospital, Bahrain.

REFERENCES

- 1. Haji BE, Kapila K, Francis IM, et al. Cytomorphological Features of Metastatic Mammary Lobular Carcinoma in Cervicovaginal Smears: Report of a Case and Review of Literature. Cytopathology 2005; 16(1): 42–48.
- 2. Uzüm N, Köse F, Ataoğlu O. Metastatic Malignant Melanoma of the Uterine Cervix: First Diagnosed on Liquid-Based Cytology. Diagn Cytopathol 2008; 36 (11): 769-72.
- 3. Perisić D, Jancić S, Kalinović D, et al. Metastasis of Lobular Breast Carcinoma to the Cervix. J Obstet Gynaecol Res 2007; 33(4): 578-80.
- 4. Bogliolo S, Morotti M, Valenzano Menada M, et al. Breast Cancer with Synchronous Massive Metastasis in the Uterine Cervix: A Case Report and Review of the Literature. Arch Gynecol Obstet 2010; 281 (4): 769-73.
- 5. Mai H, Yukiko M, Sachi N, et al. Metastasis Breast Cancer to the Uterine Cervix Mimicking a Giant Leiomyoma. Nagoya J Med Sci 2012; 74: 347 –51.
- 6. Ustaalioglu BB, Bilici A, Seker M, et al. Metastasis of Lobular Breast Carcinoma to the Uterus in a Patient under Anastrozole Therapy. Onkologie 2009; 32(7): 424-6.
- 7. Ogino A, Nomizu T, Gonnda K, et al. A Case of Breast Cancer Metastasizing to Cervix after Resection of Pancreatic Metastasis. Breast Cancer 2003; 10(3): 284-8.

- 8. Bryson CA, De Courcy-Wheeler RH, Wallace RJ. Breast Cancer Metastasizing To the Uterine Cervix. Ulster Med J 1999; 68(1): 30-2.
- 9. Schnabel F, Billig J, Cimeno A, et al. Pregnancy-Associated Breast Cancer and Increased Risk of Pregnancy-Associated Recurrence: A Case Report. J Med Case Rep 2012; 6(1):144.
- 10. Schedin P. Pregnancy-associated breast cancer and metastasis. Nat Rev Cancer 2006; 6(4):281-91.
- 11. Royal College of Obstetricians and Gynaecologists. Breast Cancer Pregnancy: Green-top guideline No. 12. Available at: http://www.rcog.org.uk/files/rcog-corp/GTG12PregBreastCancer.pdf. Accessed in January 2012.