Medical Quiz

Saeed Al Hindi, MD, CABS, FRCSI*

A twelve-year-old male presented with pain and discharge from the right big toe of one-month duration. No history of trauma or fever. The patient was managed initially at a local health center and was referred to Salmaniya Medical Complex outpatient clinic.

Look at the figure below and answer the following questions.

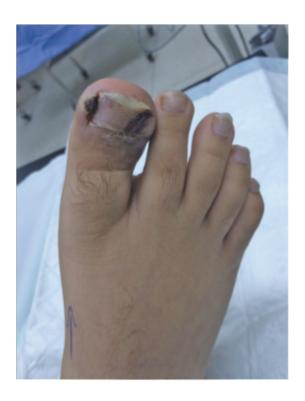

- Q1. Describe the findings in the figure.
- Q2. Mention three associated anomalies with this condition.
- Q3. What is the diagnosis?

Answers on page 69

Assistant Professor, Arabian Gulf University Consultant Pediatric Surgeon Salmaniya Medical Complex Kingdom of Bahrain E-mail: sjalhindi@gmail.com