

MEDICAL QUIZ

Dr Akbar Mohsin Mohammed



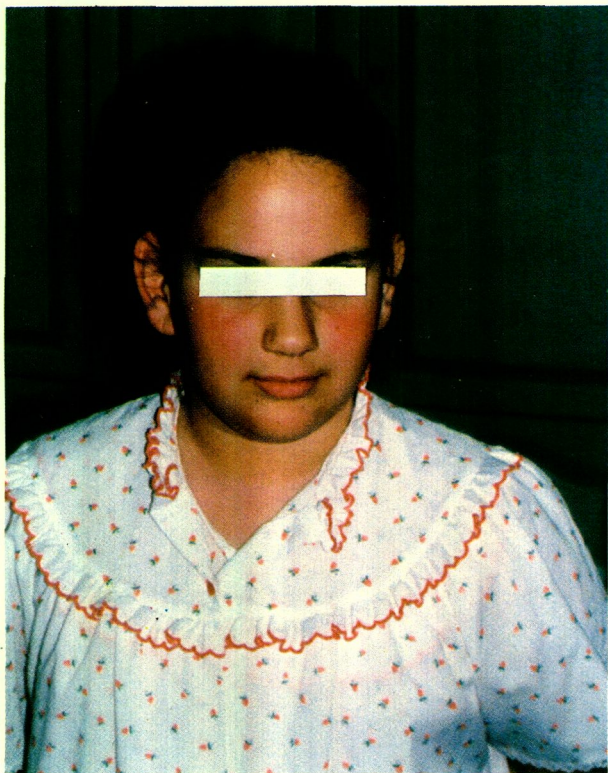

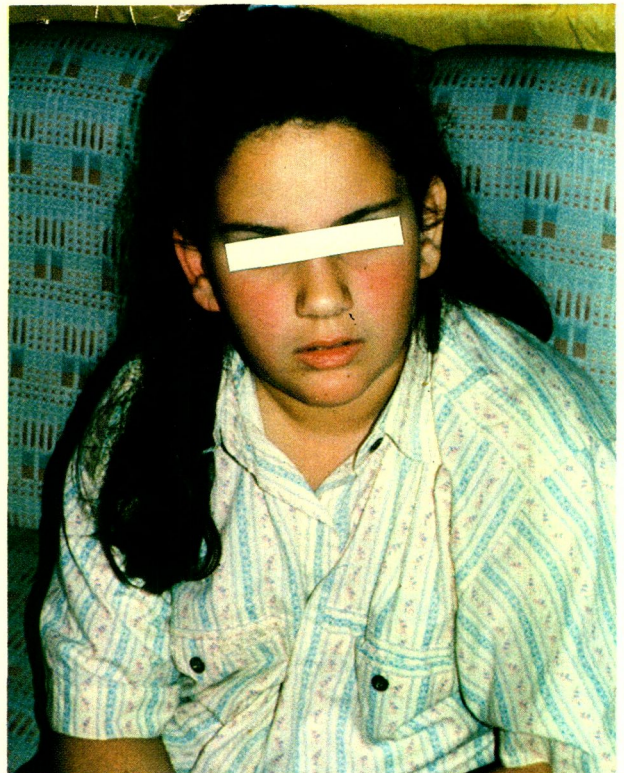

This is the photograph of a previously healthy 10 year old girl who woke up with these facial findings as shown on the photograph, malaise and a low grade fever. The rest of the physical examination was within normal limits.

- Q1. Describe the facial findings?
- Q2. What is your differential diagnosis?
- Q3. What is the most likely diagnosis?

Answers on Page No. 41
