# Holmium Laser in Treating Large Para-Pelvic Renal Cysts - Experience in Bahrain Defence Force Hospital

Omar Alhamdan, MD\* Abdullah Alomran, MD\*\* Ayman Raees, MBBCh BAO(NUI)\*\*

# **ABSTRACT**

The incidence of simple renal cysts varies in the literature, ranging from 10.7% to 23%. While the majority of cysts appear to be mostly asymptomatic, it has been documented that they may potentially be a cause of abdominal or flank pain, raised blood pressure, hematuria or obstructive uropathy. We present a case of 73 year old female with chronic right flank pain and recurring renal stone disease. Imaging revealed a large parapelvic right simple renal cyst which was drained successfully with the aid of ureteroscopic laser treatment.

Keywords: Renal cyst, Hematuria, Uropathy, Parapelvic

## **INTRODUCTION**

The reported incidence of simple renal cysts varies in the literature; a retrospective study conducted in Taipei among 577 individuals estimates the overall prevalence of simple renal cysts to be 10.7%1. Another study that took place in Germany from 2008 to 2012 and enrolled 2063 participants estimated the prevalence of Bosniak class 1 cysts independent of higher-grade cysts to approximately be 23%2. While the majority of simple renal cysts are left untreated with or without regular follow in select cases, interventions in renal cyst are aimed towards pain control (which likely results from compression of nearby parenchyma) in addition to potential complications such as obstructive uropathy and hypertension3. Though clear guidelines of non-conservative management are yet to be fully elucidated, several modalities have already been widely implemented such as percutaneous aspiration with or without instillation of sclerosing substances<sup>4,5</sup> and laparoscopic unroofing<sup>6</sup>. In addition, ureteroscopic approaches have been documented in the literature as a management tool for parapelvic cysts7-10. To our knowledge no cases have been reported in our country - Bahrain, or the gulf region, and so we report this case as an early experience of endourologic-based holmium-assisted drainage of parapelvic renal cyst.

# **CASE**

This is the case of a 73-year-old female with the medical history of diabetes mellitus, hypertension, chronic obstructive pulmonary disease and recurrent nephrolithiasis. She is a recurring patient in the urology clinic given her background of renal stones which necessitated 4 interventions in the past. In February, 2020 she presented to our clinic with persistent right flank pain, moderate in severity non-radiating and affecting her life style ultimately leading her to seek medical attention. There were no other associated symptoms. Laboratory results were unremarkable. Non-contrast computed tomography (CT) Imaging of the abdomen was obtained and revealed a large right parapelvic renal cyst measuring 7x5 cm with apparent thinning of the ipsilateral renal cortex; no evidence of renal stones, hydronephrosis or other urinary tract pathologies were noted (Figure 1). DTPA scan with Lasix wash out revealed decreased function of the right kidney with element of

obstructed flow. The patient was advised for intervention; however, seemed to adamantly refuse it and opted to continue conservative management with regular follow up visits and renal function monitoring. She was not regular in her visits and was advised for a ureteroscopic evaluation of her collecting system which she eventually agreed to. On the 11th of August 2021, the patient under went right flexible ureteroscopy; pre-instrumentation retrograde pyelogram demonstrated a compressed collecting system suggestive of a non-communicating right parapelvic cyst. Under direct ureterocsopic vision the cyst wall was identified and incised using a 200 micron fiber holmium laser and through the outflow channel of the scope, cyst content was aspirated using a 20cc syringe and a sample was sent for analysis. Following this, a size 6/24 Double-J stent was placed through the cyst and left in-situ to ensure healing around it for continuous cyst drainage. The patient had uneventful postoperative stay was discharged home on the same day. On follow up visit - postoperative day 7, the patient stated that the pain on presentation had completely dissipated; however, some stent discomfort was noted especially on urination. On 23rd of September (Postoperative day 50), the patient underwent right DJ stent removal and was discharged the same day. Follow up CT results 2 weeks post DJ stent removal demonstrated near-complete resolution of the cyst with a residual 2x2.5cm residual content (Figure 2), and on 2 monthly patient achieved symptomatic relief.

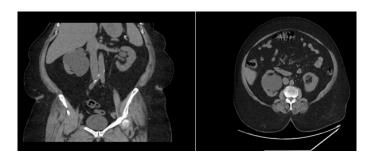

**Figure 1:** Coronal and Axial Non-contrast CT abdomen images demonstrating a large right parapelvic simple renal cyst measuring 7x5cm

- \* Urologist
  Bahrain Defence Force Hospital, Bahrain.
  E-mail: oalhamda@gmail.com
- \*\* Urologist

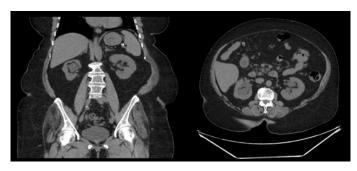

**Figure 2:** Coronal and Axial Non-contrast CT abdomen images: Post-intervention shrinkage of the right parapelvic renal cyst measuring 2x2.5cm

## **DISCUSSION**

Though the majority of cysts are seldom troublesome and mostly asymptomatic, it has been noted that simple renal cysts may potentially because of abdominal or flank pain, raised blood pressure, hematuria or obstructive uropathy; especially when these cysts are large enough<sup>11</sup>. Clear guidelines, approach preferences and indications to intervention in simple cystic renal lesions are yet to be standardized; however, the majority of cases appear to revolve around the afore mentioned potential complications that these cysts are believed to be antecedent for<sup>3</sup>. Several measures of intervention have been documented by authors. Simple imaging-guided (Ultrasound or CT) cyst aspiration is one of these measures; albeit highly cost-effective, it carries a high recurrence risk resulting for persistence of the secretory epithelium lining the cyst. Overcoming this obstacle via instillation of a variety sclerosing agents has been attempted; however, seems to pose several technical challenges such as the choice of agent, the potential for local and systemic adverse events, the availability and cost-effectiveness<sup>12</sup>. Laparoscopic cyst decortication appears to be a suitable option for larger cysts and in cases of failed aspiration and sclerotherapy. The overall recurrence risk following laparoscopy is 19% and the duration of hospitalization post appears to be between 1 to 6.4 days. Though reported in a minority, complications such as renal pelvis injuries, bleeding, urine leaks have been reported following laparoscopy<sup>3</sup>. Ureteroscopic cyst drainage appears to carry fairly good results in select patient, with successful pain relief in 87% of individuals, cyst shrinkage (Mean of 6.8 cm to 1.3cm)<sup>7</sup>. Meticulous selection of patients is advised however, given that retrograde ureteroscopic approach, in essence, depends on cysts being in direct relation to the collecting system<sup>7</sup>. Pre-operative CT imaging with or without contrast in an attempt to establish that relationship is advised prior to patient counselling. Intraoperatively, surgeons must take extra care to avoid injuring renal parenchyma or hilar structures. Cyst wall is relatively transparent as opposed to the rest of the pelvic wall. In addition, instillation of methylene blue may aid in the locating the cyst intraoperatively8. Finally, though rare, patients must be informed about the possibility of pain persistence, failure of complete drainage or cyst recurrence, urosepsis and injuries the kidney and related structures.

#### **CONCLUSION**

All in all, ureteroscopic cyst drainage is a valuable, minimally invasive and reasonably safe treatment option of problematic simple renal cysts. Though success in terms of pain relief, short

operative time and postoperative recovery parameters have been recorded, case selection and is yet to be clarified and extended long term studies are yet to be done. We aspire to and encourage the development of a standardized approach to simple renal cysts ureteroscopicely in the future.

**Authorship Contribution:** All authors share equal effort contribution towards (1) substantial contributions to conception and design, acquisition, analysis and interpretation of data; (2) drafting the article and revising it critically for important intellectual content; and (3) final approval of the manuscript version to be published. Yes.

Potential Conflict of Interest: None.

Competing Interest: None.

Acceptance Date: 27 December 2021

## **REFERENCES**

- Chang CC, Kuo JY, Chan WL, et al. Prevalence and Clinical Characteristics of Simple Renal Cyst. J Chin Med Assoc 2007;70(11):486-91.
- Mensel B, Kühn JP, Kracht F, et al. Prevalence of Renal Cysts and Association with Risk Factors in a General Population: an MRI-Based Study. Abdom Radiol 2018;43(11):3068-74.
- 3. Eissa A, El Sherbiny A, Martorana E, et al. European Section of Uro-Technology (ESUT). Non-conservative management of Simple Renal Cysts in Adults: a Comprehensive Review of Literature. Minerva Urol Nefrol 2018;70(2):179-92.
- Fontana D, Porpiglia F, Morra I, et al. Treatment of Simple Renal Cysts by Percutaneous Drainage with Three Repeated Alcohol Injections. Urol 1999;53(5): 904-7.
- Zerem E, Imamovíc G, Omerovíc S. Symptomatic Simple Renal Cyst: Comparison of Continuous Negative-Pressure Catheter Drainage and Single-Session Alcohol Sclerotherapy. Am J Roentgenol 2008;190(5):1193-7.
- Atug F, Burgess SV, Ruiz-Deya G, et al. Long-term Durability of Laparoscopic Decortication of Symptomatic Renal Cysts. Urol 2006;68(2):272-5.
- Li EC, Hou JQ, Yang LB, et al. Pure Natural Orifice Translumenal Endoscopic Surgery Management of Simple Renal Cysts: 2-year Follow-Up Results. J Endourol 2011;25(1):75-80.
- 8. Mao X, Xu G, Wu H, et al. Ureteroscopic management of asymptomatic and symptomatic simple parapelvic renal cysts. BMC Urol 2015;15:48.
- 9. Dirie NI, Male M, LU Y, et al. The Novel Use of Flexible Ureteroscopy and Holmium: YAG Laser in the Management of Parapelvic Renal Cysts. Urol Nephrol 2016;3(3):89-93.
- 10. Chen Y, Wang R, Shen X, et al. Ultrasonography-Assisted Flexible Ureteroscope for the Treatment of Parapelvic Renal Cysts: A Comparison Between the 1470-nm Diode Laser and the Holmium Laser. Exp Ther Med 2021;21(2):172.
- 11. Waterman J. Diagnosis and Evaluation of Renal Cysts. Prim Care 2014;41(4):823-35.
- 12. Skolarikos A, Laguna MP, De La Rosette JJ. Conservative and Radiological Management of Simple Renal Cysts: a Comprehensive Review. BJU Int 2012;110(2):170-8.