

MEDICAL QUIZ

AKBAR M MOHAMMAD, MD, FAAP*



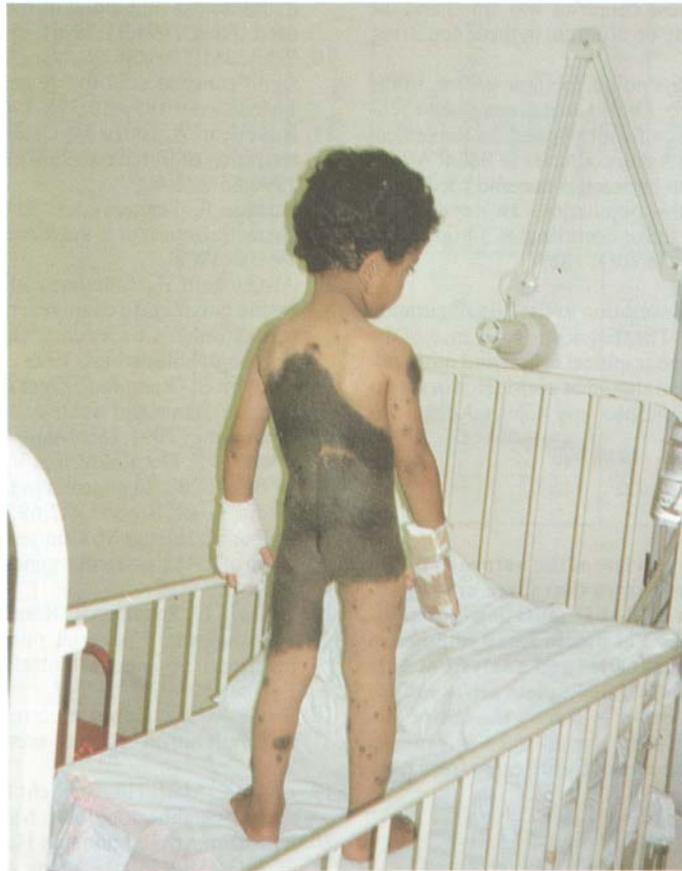

This 3 year old boy was born with the lesion(s) demonstrated in the picture.

- Q1. Describe the abnormal finding(s)?
- Q2. What is your diagnosis?
- Q3. What is the natural course of the abnormal findings?