

## Medical Quiz

Saeed Alhindi, MD, CABS, FRCSI\*

A full term male infant presented with severe respiratory distress, developed immediately after birth. The general condition of the infant deteriorated rapidly requiring ventilator support. The pregnancy was uneventful. His blood tests including complete blood count, arterial blood gas and septic work up were all normal apart from mild acidosis. CT scan of the chest performed as shown below.



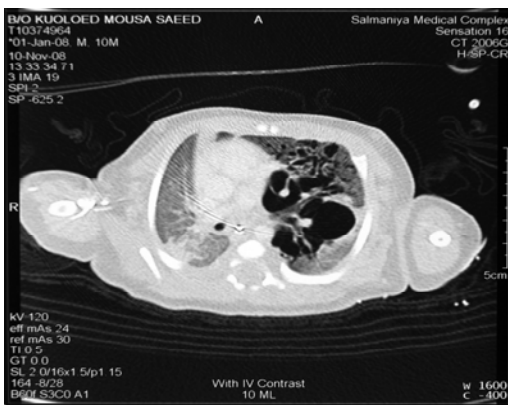

- Q.1.** Describe the abnormal findings in this CT scan.
- Q.2.** Mention three differential diagnoses.