

## Medical Quiz

Saeed Alhindi, MD, CABS, FRCSI\*

A one-year-old male patient presented with abnormal urination since birth. There was no history of trauma or urethral discharge. Look at the picture below and answer the following questions.



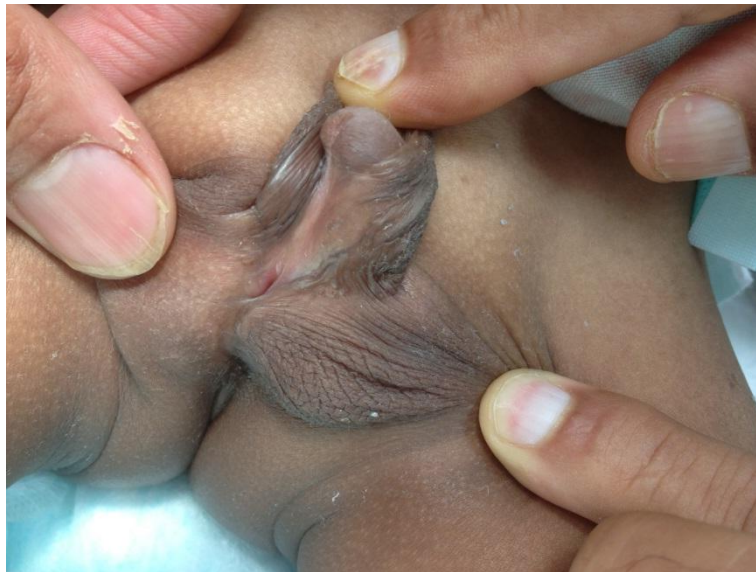

Q1. Describe the findings.

Q2. What is the diagnosis?

---

\* Assistant Professor, AGU  
Consultant Pediatric Surgeon  
Department of Surgery  
Salmaniya Medical Complex  
Kingdom of Bahrain  
Email: [sjalhindi@gmail.com](mailto:sjalhindi@gmail.com)