MEDICAL QUIZ

Saeed Alhindi, MD, CABS, FRCSI*

A premature of 37 weeks gestational age and birth weight of 2000 grams was admitted to neonatal intensive care unit of Salmaniya Medical Complex with excessive salivation after birth.

There was a history of polyhydramnios in pregnancy. Chest X-ray after 24 hour of birth was done.



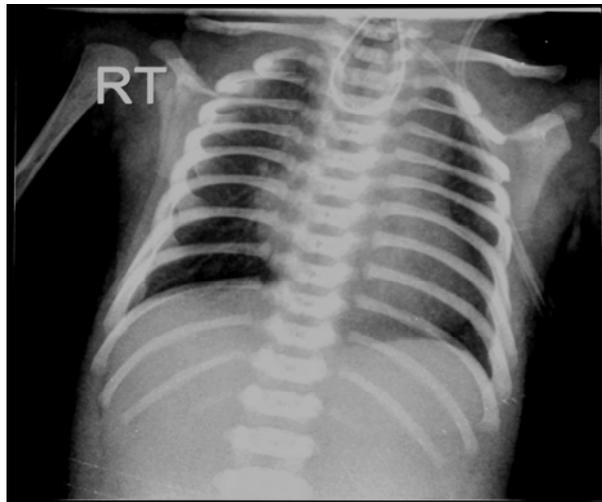

Q1. Describe the abnormal findings in the above X-ray?

Q2. Name the syndrome associated in this condition

Q3. What is the most likely diagnosis?